

Obesity-induced lymphedema in a patient with super-super obesity

GUILLERMO ENRIQUE RICO-RUBIO^{1,5}, CARLA VALENTINA VALENCIA-MÉNDEZ^{2,5}, MARIO MOLINA-AYALA^{3,5}
AND ALDO FERREIRA-HERMOSILLO^{4,5*}

¹Servicio de Dermatología, Hospital General Regional 1; ²Servicio de Endocrinología, Centro Médico Nacional del Noroeste. Ciudad Obregón, Son.; ³Servicio de Endocrinología; ⁴Unidad de investigación en Endocrinología Experimental. Hospital de Especialidades, Centro Médico Nacional Siglo XXI, Ciudad de México. México; ⁵Instituto Mexicano del Seguro Social

PRESENTATION

A 50-year-old woman was evaluated in the obesity clinic. She complained of bilateral leg pain, edema, and decreased sensibility in the soles. At first evaluation, her weight was 210 kg and height 1.60 m with a body mass index (BMI) of 82 kg/m². She was diagnosed with insulin resistance and hypertension and prescribed metformin 850 mg twice a day and losartan 50 mg twice a day. Due to the increased volume of both the legs, she was evaluated by the dermatology service that ruled out primary and secondary causes of lymphedema and during physical examination detected a positive Stemmer sign, in conclusion, she had obesity-induced lymphedema. Initial indicated treatment was compressive garments. She started with a reduction diet and achieved a weight loss of 34 kg (176 kg) with improvement of edema and pain. Nowadays, she is in expectation of bariatric surgery.

Obesity-induced lymphedema is common in patients with a BMI > 50 kg/m²¹. Its diagnosis requires exclusion of primary (genetic) and secondary causes as inguinal irradiation, lymphadenectomy, or infectious causes². Usually, it appears in declined zones



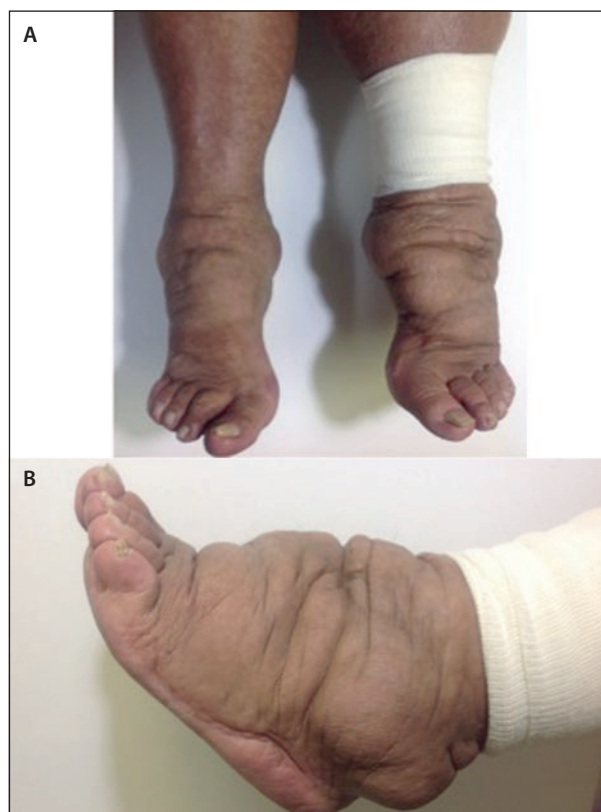

Figure 1. Obesity-induced lymphedema in a patient with super-super obesity. At first evaluation, the patient had a body mass index of 82 kg/m² and important swelling in both legs and soles (A), with hardening and thickening of the skin. Under the elastic bandages, she had ulcers due to venous insufficiency (B).

Dirección para correspondencia:

*Aldo Ferreira-Hermosillo

E-mail: aldo.nagisa@gmail.com

Fecha de recepción: 01-05-2018

Fecha de aceptación: 28-05-2018

and it improves or even disappears at the morning after horizontal leg positioning during the sleep. It is located at foot dorsum, ankle, and interior of the legs and patients have a positive Stemmer sign (skin of the dorsum of the foot cannot be pinched with the fingers)². The definite diagnosis requires lymphoscintigraphy that has a 92% of sensibility and 100% of specificity, but this technique is not fully available³. Its physiopathology is characterized by the accumulation of interstitial fluid due to lymphatics are unable to transport the volume of the lymph that is being produced (due increase of BMI) in association with the decreased muscle contraction to transport this fluid². Other theory is that lymphatic

vasculature is damaged due to mechanical compression and a chronic inflammatory process³. Its treatment includes compressive measures (garments or pneumatic compression) and treating the underlying cause (reduce BMI to 50 kg/m²)².

REFERENCES

1. Greene AK, Grant FD, Slavin SA. Lower-extremity lymphedema and elevated body-mass index. *N Engl J Med*. 2012;366:2136-7.
2. Greene AK. Diagnosis and management of obesity-induced lymphedema. *Plast Reconstr Surg*. 2016;138:111e-8e.
3. Mehrara BJ, Greene AK. Lymphedema and obesity: is there a link? *Plast Reconstr Surg*. 2014;134:154e-160e.